

## Hand Assisted Laparoscopic Hepaticodochojejunostomy

Poschong Suesat, MD

#### Hand Assisted Laparoscopic Surgery

As described by A. Darzi, M.D., FRCS, FRCSI

Palpate organs or tumors Reflect organs atraumatically **Retract structures Identify vessels** Dissect bluntly along a tissue plane Proximal control of bleeding points **Knot tying** Reducing both number of ports and instruments Accurately judge depth perception Easier to learn and perform Shorten the learning curve

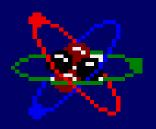

# What procedures are suitable for hand assisted laparoscopic technique?

Laparoscopically assisted procedures

Necessitated conditions for conversion

#### Laparoscopically assisted procedures

Colectomy Splenectomy Gastectomy Pancreatectomy Hepatectomy Nephrectomy Hysterectomy Tumor removal

#### **Necessitated conditions for conversion**

Bleeding Adhesion Organ injury CBD exploration Biliary by pass procedures Prolong operative time

## Hand Port System (Smith & Nephew)



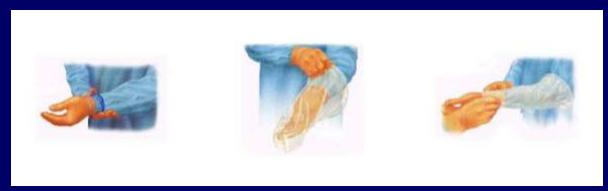



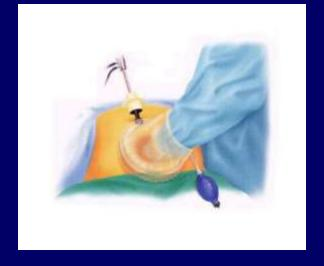

### Lap. Disc

(Johnson & Johnson)

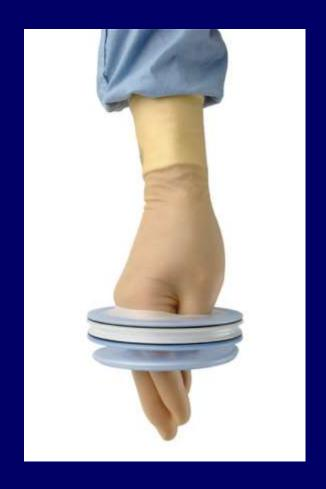

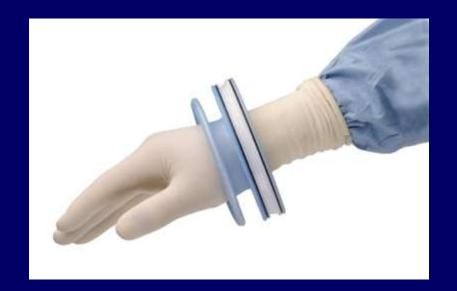

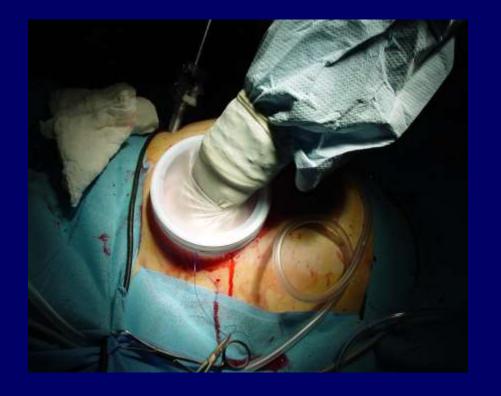

#### **The Forearm Balloon Invention**

Poschong Suesat, M.D.

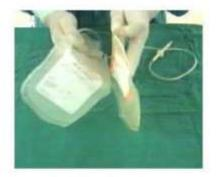

Two Transfer bags

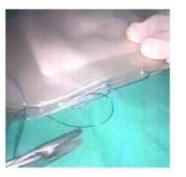

Sewing together



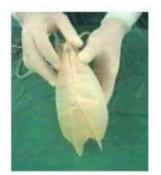

Balloon test

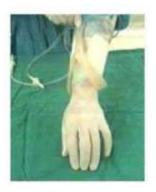

Put on The Forearm

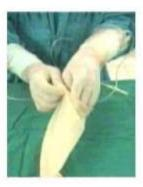

Cover with The Long Glove

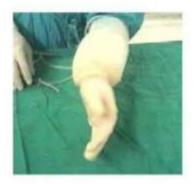

**Balloon Inflation** 

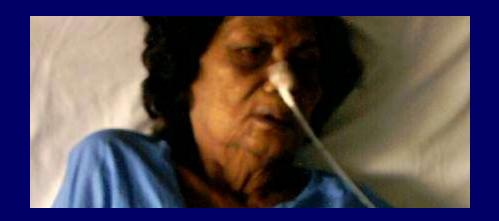

#### **History**

A 68 year-old woman

Loss of appetite, weakness for 3 weeks

Jaundice, pruritus, dark urine, acholic stools

for 1 week

#### **Physical Examination**

Deep Jaundice
Palpable right upper abdominal mass about 3 cm in diameter

#### **Investigations**

LFT Total prot 7.6, Alb 3.8, Total bili 20.5
Direct bili 13.7, SGOT 58, SGPT20
Alk P 368

#### **Ultrasound**

Dilatation of CBD and intrahepatic duct Thickening wall gall bladder

CT Biliary obstruction below cystic duct Thickening wall gall bladder Multiple lymphadenopathy

**ERCP** Obstruction at middle part of extrahepatic duct

#### Hand Assisted Hepaticodochojejunostomy

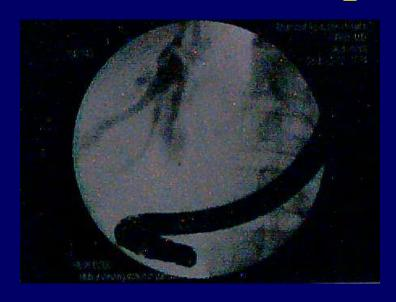

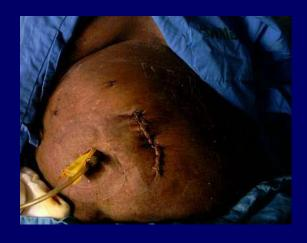

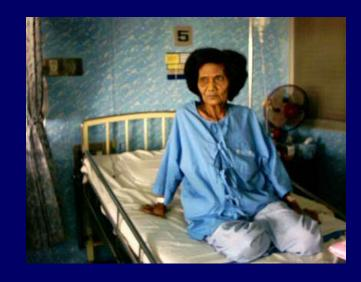

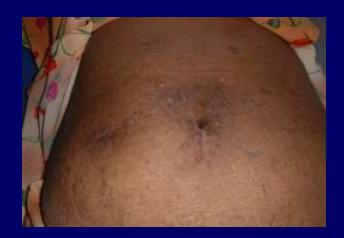



#### www.geocities.com/thaisurgery



#### Indications for bypass of the biliary tract

Benign

Multiple stones
Intrahepatic stones
Biliary tree packed with stones
Stenosis of the papilla of vater

Malignant
Unresectable tumor (Distal CBD)

#### The surgical biliary bypass procedures

Choledochoduodenostomy Choledochojejunostomy **Sphincteroplasty** Cholecystojejunostomy Hepaticodochojejunostomy